## Case Report: Dengue Hemorrhagic Fever with Ischemic Stroke

Basnayake Wasala Mudiyanselage Kumarini Eranthika Basnayake, <sup>1\*</sup> Kaluachchi Gamage Samanthi Kumari Somaratne, <sup>1</sup> Chathuri Udeshika Goonetilleke, <sup>1</sup> Pattiniya Markkala Yasoma Indrani Tilakaratna, <sup>2</sup> and Udaya Kumara Ranawaka <sup>1</sup> Colombo North Teaching Hospital, Ragama, Sri Lanka; <sup>2</sup> Faculty of Medicine, University of Kelaniya, Ragama, Sri Lanka

Abstract. Several neurological manifestations are recognized in dengue infection, but stroke is a rare complication. We report a case of ischemic stroke in a patient with dengue hemorrhagic fever. A 52-year-old previously healthy male presented with a history of fever for 2 days, and left-sided weakness and numbness of sudden onset. MRI scanning showed a right-sided thalamic lacunar infarct. Diagnosis of dengue fever was made based on leuco-thrombocytopenia, positive dengue nonstructural protein-1 (NS-1) antigen, and positive dengue IgM antibodies. Severity of limb weakness correlated with the critical phase of dengue hemorrhagic fever (DHF). He was discharged home with good recovery from neurological symptoms and disability. Strokes are rare in dengue, and are mainly hemorrhagic strokes related to thrombocytopenia. Ischemic stroke is even rarer. More evidence is needed for confirmation of dengue as a pathogenic mechanism of ischemic stroke.

## CASE PRESENTATION

A 52-year-old previously healthy man presented to a Sri Lankan tertiary care hospital with a history of fever, headache, and arthralgia of 2 days. There was associated nausea and loss of appetite but no respiratory, urinary, gastrointestinal, or musculoskeletal symptoms were reported. He had a dull global headache without photophobia, phonophobia, or symptoms suggestive of increased intracranial pressure. On the second day of his illness, he had developed left sided face-arm-leg weakness and numbness of sudden onset. There was no altered sensorium, dysarthria, or dysphagia, and he was able to mobilize independently despite the weakness. He was a nonsmoker and a social drinker.

On admission, he was febrile with a temperature of 38.6°C and was dehydrated. There was no plethora or lymphadenopathy. He had a blood pressure of 120/80 mm of Hg and a pulse rate of 96 bpm, and examination of the precordium, lungs and abdomen were normal. The Glasgow Coma Scale was 15/15 and he was well oriented. A left face-arm-leg hemiparesis was noted (power grade 4/5 on the Medical Research Council [MRC] scale). Cranial nerve examination was normal, except for the left upper motor neuron type facial palsy. Deep tendon reflexes were normal and the plantar reflexes were flexor bilaterally. There was no objective sensory impairment or cerebellar involvement. He was able to walk independently. Stroke severity as measured by the National Institutes of Health Stroke Scale (NIHSS) score was 3 (on a scale of 0-42, higher scores indicating more severe strokes) on admission.

A diagnosis of dengue fever was made based on leucopenia, thrombocytopenia, and positive non-structural protein-1 (NS-1) antigen test for dengue, and subsequently by positive dengue IgM antibody test. His initial random blood glucose, renal functions, coagulation profile, C-reactive protein, and erythrocyte sedimentation rate (ESR) values were within normal limits. Urine analysis did not reveal hematuria. Liver transaminases were elevated compatible with dengue fever. A noncontrast CT scan of the brain showed a right-sided

The patient entered the critical phase of dengue hemorrhagic fever (DHF) when the platelet count was 12,000/μL, and a focused ultrasound scan confirmed fluid leakage with pericholecystic fluid and free fluid in the hepatorenal pouch. The severity of limb weakness correlated with the disease progression of dengue fever. The left upper and lower limb power was grade 4/5 (MRC scale) at the beginning of the ascending phase of DHF, and weakness progressed to grade 3/5 requiring support for mobilization towards the peak of the ascending phase and during the first half of the descending phase. However, he did not develop other neurological complications and remained hemodynamically stable. He recovered from the critical phase of DHF with only supportive therapy including careful monitoring and fluid management. The timeline of important clinical events is shown below (Supplemental Table 2).

He was transferred to the hospital stroke unit after recovering from dengue for further management. With the recovery of thrombocytopenia, he was started on anti-platelet therapy. Stroke risk factor evaluation revealed elevated fasting blood glucose (198 mg/dL) and HbA1C (6.7%), and he was started on oral hypoglycemic medications. His 2D-echocardiogram and carotid Doppler scan were normal. He made a good neurological recovery with multi-disciplinary rehabilitation and was discharged home. He was followed up at the stroke clinic, and at 6 months was found to have complete recovery with no residual weakness and independence in all daily activities.

## DISCUSSION

Dengue fever is an arboviral disease transmitted by mosquito vectors *Aedes aegypti* and *Aedes albopictus*. <sup>1</sup> It is the most common mosquito-borne viral illness in Sri Lanka, <sup>2</sup> with yearly epidemics following monsoon rains when

thalamic lacunar infarct, which was later confirmed by a MRI scan that showed a T2 and FLAIR high intensity area with mild diffusion restriction and peripheral enhancement in the right thalamus (Figure 1). Lumbar puncture was not performed because of severe thrombocytopenia. He was managed according to the current Sri Lankan dengue practice guidelines. Summary of important investigations available from the day of admission (third day of the illness) is shown (Supplemental Table 1).

<sup>\*</sup>Address correspondence to B. W. M. K. E. Basnayake, Ward 21, University Medical Unit, Colombo North Teaching Hospital, Ragama, Sri Lanka. E-mail: kbasnayake89@gmail.com

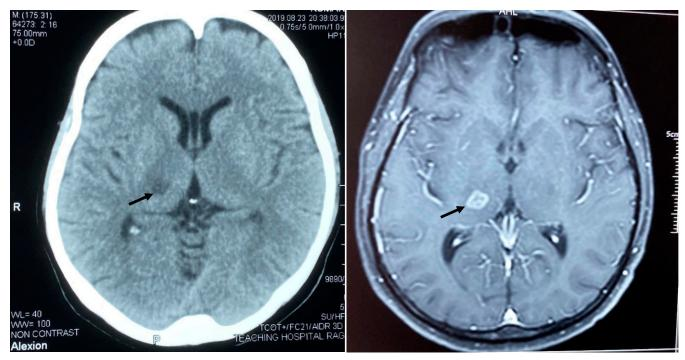

FIGURE 1. Non contrast CT scan (left) and Contrast-enhanced MRI brain (right) showing right thalamic infarct (arrow).

conditions are optimal for mosquito breeding. The highest number of globally notified dengue cases was reported in 2019, with more than four million cases reported from all regions of the world.<sup>3</sup> It is now recognized to be a disease with multi-organ involvement.

Neurological complications are well described in dengue but thought to be uncommon. The spectrum of neurological manifestations in dengue is diverse and can be related to neurotropic effects of the virus (e.g., meningitis, encephalitis, myositis, myelitis), systemic complications (e.g., encephalopathy), or post-infectious immune mediated phenomena (e.g., acute disseminated encephalomyelitis, Guillain-Barré syndrome).<sup>4</sup>

Stroke is a rarely reported neurological manifestation in dengue infection.<sup>5</sup> Stroke was not observed among 45 patients with neurological involvement in a study of 486 patients with dengue in India.<sup>6</sup> In a Sri Lankan study of 295 patients with dengue fever, neurological complications were reported in 12 patients, but strokes were not seen.<sup>7</sup> Similarly, stroke has not been reported in several other case series detailing neurological involvement in dengue.<sup>8–11</sup> The majority of strokes reported in dengue are hemorrhagic in nature, <sup>12–15</sup> and increased capillary permeability, plasma leakage, and vasculitis are thought to be the underlying pathogenic mechanisms for hemorrhagic stroke.<sup>5</sup>

Thrombotic phenomena involving both arterial and venous circulations are described in dengue infection. These include myocardial infarction, <sup>16,17</sup> cerebral venous thrombosis, <sup>18</sup> deep vein thrombosis, <sup>19</sup> and pulmonary embolism. <sup>20,21</sup> The underlying pathophysiological basis for thrombotic events in dengue is poorly understood. Several hematological disturbances including cytokine storm secondary to antibody-dependent enhancement, increased immune complex formation, and complement activation are suggested as possible mechanisms. <sup>22</sup> Loss of endothelial nonthrombogenic protective factors and

expression of thrombomodulin by the infected endothelial cells facilitating a procoagulant hemotasis are described even in very early stages of severe dengue infection.<sup>23,24</sup> However, none of these mechanisms have been described related to ischemic strokes in dengue.

Published literature on ischemic stroke in dengue fever is limited to a few case reports.<sup>5,25–30</sup> The pathogenesis postulated includes meningo-vasculitis and a transient hypercoagulable state following plasma leakage. 6,31,32 In our patient, the observed correlation of neurological disability with the severity of thrombocytopenia and plasma leakage lends support to a transient hypercoagulable state being a possible pathogenic mechanism. A similar observation was made in a case report by Liou in 2008.<sup>25</sup> Intracranial vasculitis has been reported in a child with ischemic stroke and positive dengue serology. 33 However, MRI angiography did not reveal vascular abnormalities in our patient. Cardiac dysfunction is described in dengue<sup>34</sup> and can be a potential cause of ischemic stroke in these patients, but there is no evidence of possible cardiogenic embolism in the reported cases. In our patient, cardiogenic embolism was unlikely to be the possible stroke mechanism, as the clinical subtype was a lacunar syndrome, neuroimaging confirmed a lacunar infarct, and ECG and 2D echocardiogram were normal (although Holter monitoring was not performed). A summary of the key findings from previous publications of ischemic stroke in dengue is given in Supplemental Table 3.

Currently, management of dengue fever is limited to supportive care with carefully tailored fluid resuscitation. Immune-mediated mechanisms may play a role in thrombocytopenia in dengue infection, 35 and correction of thrombocytopenia with steroids or intravenous immunoglobulin (IVIG) may help improve stroke outcomes. 25 However, no benefit of steroids or IVIG has been shown in clinical trials on

dengue management,<sup>36</sup> and their place in clinical practice is

Patients may present with symptoms related to stroke prior to the onset of symptoms of dengue. <sup>5</sup> Using antiplatelet therapy or thrombolysis oblivious to the underlying dengue infection with thrombocytopenia in such patients may lead to fatal bleeding complications. <sup>37</sup>

In conclusion, ischemic stroke is a rare complication of dengue fever. The pathogenic mechanisms and treatment options of ischemic stroke in dengue fever need further study. It is important to exclude the possibility of dengue fever in the management of ischemic stroke in endemic countries, as thrombolysis, endovascular treatment and anti-platelet treatment could have fatal consequences in patients with unrecognized thrombocytopenia.

Received June 2, 2021. Accepted for publication September 28, 2021.

Published online November 15, 2021.

Note: Supplemental tables appear at www.aitmh.org.

Acknowledgments: We would like to thank all the staff members of the stroke unit, Colombo North Teaching Hospital, Ragama, Sri Lanka. The American Society of Tropical Medicine and Hygiene (ASTMH) assisted with publication expenses.

Financial support: No financial support was sought or secured in relation to this article.

Authors' addresses: B. W. M. K. E. Basnayake, K. G. S. K. Somaratne, and C. U. Goonetilleke, Colombo North Teaching Hospital, Ragama, Sri Lanka, E-mails: kbasnayake89@gmail.com, ssomaratne123@gmail.com, and chathuri86goonetilleke@gmail.com. P. M. Y. I. Tilakaratna and U. K. Ranawaka, Faculty of Medicine, University of Kelaniya, Ragama, Sri Lanka, E-mails: ythilakaratna@gmail.com and udayaran@yahoo.com.

## **REFERENCES**

- Kraemer MU et al., 2015. The global distribution of the arbovirus vectors Aedes aegypti and Ae. albopictus. eLife 4: e08347.
- Weekly Epidemiological Report—Sri Lanka, 2013. Vector-borne Viral Infections. Available at: http://www.epid.gov.lk/web/ images/pdf/wer/2013/vol\_40\_no\_21\_english.pdf. Accessed February 16, 2020.
- Cogan JE, 2020. Dengue and Severe Dengue. Available at: https://www.who.int/news-room/fact-sheets/detail/dengue-and-severe-dengue. Accessed May 30, 2020.
- 4. Murthy J, 2010. Neurological complications of dengue infection. *Neurol India 58:* 581.
- Mathew S, Pandian JD, 2010. Stroke in patients with dengue. *J Stroke Cerebrovasc Dis* 19: 253–256.
- Sahu R, Verma R, Jain A, Garg RK, Singh MK, Malhotra HS, Sharma PK, Parihar A, 2014. Neurologic complications in dengue virus infection: a prospective cohort study. *Neurology 83*: 1601–1609.
- Tun MMN, Muthugala R, Nabeshima T, Rajamanthri L, Jayawardana D, Attanayake S, Soe AM, Dumre SP, Ando T, Hayasaka D, 2020. Unusual, neurological and severe dengue manifestations during the outbreak in Sri Lanka, 2017. *J Clin Virol* 125: 104304.
- Verma R, Sharma P, Garg RK, Atam V, Singh MK, Mehrotra HS, 2011. Neurological complications of dengue fever: experience from a tertiary center of north India. *Ann Indian Acad Neurol* 14: 272–278.
- Misra UK, Kalita J, Syam UK, Dhole TN, 2006. Neurological manifestations of dengue virus infection. J Neurol Sci 244: 117–122.

- Araújo FM, Araújo MS, Nogueira RM, Brilhante RS, Oliveira DN, Rocha MF, Cordeiro RA, Araújo RM, Sidrim JJ, 2012. Central nervous system involvement in dengue: a study in fatal cases from a dengue endemic area. Neurology 78: 736–742.
- Misra UK, Kalita J, Mani VE, Chauhan PS, Kumar P, 2015. Central nervous system and muscle involvement in dengue patients: a study from a tertiary care center. J Clin Virol 72: 146–151.
- Carod-Artal FJ, 2019. Neurological complications associated with dengue virus infection. Rev Neurol 69: 113–122.
- Verma R, Sahu R, Singh AS, Atam V, 2013. Dengue infection presenting as ischemic stroke: an uncommon neurological manifestation. *Neurol India* 61: 317–318.
- Vargas-Sánchez A, Chiquete E, Gutiérrez-Plascencia P, Castañeda-Moreno V, Alfaro-Castellanos D, Paredes-Casillas P, Ruiz-Sandovala JL, 2014. Cerebellar hemorrhage in a patient during the convalescent phase of dengue fever. J Stroke 16: 202–204.
- Kumar J, Kumar A, Gupta S, Jain D, 2007. Neurological picture.
  Dengue hemorrhagic fever: an unusual cause of intracranial haemorrhage. J Neurol Neurosurg Psychiatry 78: 253.
- Umakanth M, 2017. Dengue fever complicated with Non-STEMI. Saudi J Med Pharm Sci 3: 704–706.
- Lin S-C, Huang C-H, Lin C-Y, Lee W-H, Su H-M, Lin T-H, Lai W-T, Sheu S-H, Hsu P-C, 2016. Dengue virus infection complicated with simultaneous multivessel ST elevation myocardial infarction. J Microb Immun Inf 49: 619.
- Vasanthi N, Vairamon PM, Gowtham T, Das AK, 2015. Unusual presentation of dengue fever-cerebral venous thrombosis. J Clin Diagn Res 9: Od09–Od10.
- Ranasinghe KMIU, Dissanayaka D, Thirumavalavan K, Seneviratne M, 2020. An unusual case of dengue shock syndrome complicated by ilio-femoral deep vein thrombosis; a case report. BMC Infect Dis 20: 335.
- Dissanayake N, Pathirana A, Amarasekara H, Siriwardane C, Marasinghe I, Jayasekara R, 2019. Life threatening thrombo embolic event following dengue hemorrhagic fever. Sri Lankan J Cardiol 2: 69–72.
- da Costa PS, Ribeiro GM, Junior CS, da Costa Campos L,
  Severe thrombotic events associated with dengue fever, Brazil. Am J Trop Med Hyg 87: 741–742.
- Mairuhu AT, Mac Gillavry MR, Setiati TE, Soemantri A, ten Cate H, Brandjes DP, van Gorp EC, 2003. Is clinical outcome of dengue-virus infections influenced by coagulation and fibrinolysis? A critical review of the evidence. *Lancet Infect Dis 3*: 33–41.
- Cabello-Gutiérrez C, Manjarrez-Zavala ME, Huerta-Zepeda A, Cime-Castillo J, Monroy-Martínez V, Correa BB, Ruiz-Ordaz BH, 2009. Modification of the cytoprotective protein C pathway during dengue virus infection of human endothelial vascular cells. *Thromb Haemost 101*: 916–928.
- Wills BA et al., 2002. Coagulation abnormalities in dengue hemorrhagic fever: serial investigations in 167 Vietnamese children with dengue shock syndrome. Clin Infect Dis 35: 277–285.
- Liou L-M, Lan S-H, Lai C-L, 2008. Dengue fever with ischemic stroke: a case report. Neurologist 14: 40–42.
- Manappallil RG, 2016. Ischemic stroke following dengue fever: a case report. Asian J Med Sci 7: 107–108.
- Seet RC, Lim EC, 2007. Dysarthria-clumsy hand syndrome associated with dengue type-2 infection. J Neurol 254: 1129– 1130.
- Yoganathan S, Sudhakar SV, Priyambada L, Thomas M, 2017.
  Stroke in a child with dengue encephalopathy. Ann Indian Acad Neurol 20: 329–331.
- Herath HMM, Hewavithana JS, De Silva CM, Kularathna OAR, Weerasinghe NP, 2018. Cerebral vasculitis and lateral rectus palsy—two rare central nervous system complications of dengue fever: two case reports and review of the literature. J Med Case Reports 12: 100.
- Estofolete CF, Milhim BHGA, Zini N, Scamardi SN, Selvante JD, Vasilakis N, Nogueira ML, 2020. Flavivirus infection associated with cerebrovascular events. *Viruses* 12: 671.

- Li GH, Ning ZJ, Liu YM, Li XH, 2017. Neurological manifestations of dengue infection. Front Cell Infect Microbiol 7: 449.
- Li HM, Huang YK, Su YC, Kao CH, 2018. Risk of stroke in patients with dengue fever: a population-based cohort study. CMAJ 190: E285–E290.
- Nanda SK, Jayalakshmi S, Mohandas S, 2014. Pediatric ischemic stroke due to dengue vasculitis. *Pediatr Neurol* 51: 570–572.
- Estofolete CF, de Oliveira Mota MT, Bernardes Terzian AC, de Aguiar Milhim BHG, Ribeiro MR, Nunes DV, Mourão MP, Rossi SL, Nogueira ML, Vasilakis N, 2019. Unusual clinical
- manifestations of dengue disease—real or imagined? *Acta Trop 199:* 105134.
- Funahara Y, Ogawa K, Fujita N, Okuno Y, 1987. Three possible triggers to induce thrombocytopenia in dengue virus infection. Southeast Asian J Trop Med Public Health 18: 351–355.
- 36. Rajapakse S, 2011. Dengue shock. *J Emerg Trauma Shock 4*: 120–127.
- Zulkepli NS, 2018. PP051 Antiplatelet in dengue patient with acute coronary syndrome; a treatment turn misfortune. Malaysian J Emergency Med 3: 73.