Contents lists available at ScienceDirect

Toxicon: X

journal homepage: www.journals.elsevier.com/toxicon-x

Chronic health effects and cost of snakebite

Anuradhani Kasturiratne^a, David G. Lalloo^b, H. Janaka de Silva^{a,*}

^a Faculty of Medicine, University of Kelaniya, Ragama, Sri Lanka ^b Liverpool School of Tropical Medicine, UK

ARTICLE INFO

Handling Editor: Raymond Norton

Keywords: Snakebite Socio-economic burden Cost Chronic health effects Physical disability Psychological effects

ABSTRACT

The burden of disability among survivors and the socio-economic impact of snakebite have not been adequately researched. We reviewed original research articles, case reports and small case series relating to chronic physical, mental and psycho-social disability and economic burden of snakebite. Both physical and psychological health problems seem common in snakebite survivors and can lead to disability and loss of productivity. Chronic physical health effects, musculoskeletal disability being the commonest, can be largely attributed to limited and delayed access to optimal treatment of acute envenoming. The economic burden is considerable, and includes health system costs, out-of-pocket expenditure and opportunity costs, with regional variations. Health systems should be more responsive to needs and circumstances of bite victims, and a more holistic approach should be developed in the treatment of snakebite which incorporates the management of chronic health effects.

1. Introduction

Snakebite envenoming causes significant morbidity and mortality in tropical and subtropical countries in Africa, Asia, Oceania and Latin America (Kasturiratne et al., 2008). Most of the morbidity and mortality occurs in young adults living and working in farming and other labour intensive occupations in impoverished rural areas. The combination of poor access to often sub-optimal health services, scarcity of effective and safe antivenom, and the burden placed on families and communities due to snakebite victims with disability, many of whom are young and economically productive, is very likely to result in a considerable medical, social and economic toll (Hansdak et al., 1998). Despite their importance, neither the burden of disability among survivors nor the socio-economic impact of snakebite have been adequately researched.

Most snakebite-related research is focussed on the epidemiology and clinical aspects of acute envenoming and mortality, which understandably take priority in countries struggling with inadequate resources to manage and save the lives of snakebite victims. Although recommendations have been made that assessments of snakebite burden should include chronic disability and related socio-economic costs, obtaining reliable data on these aspects is challenging. There are several reasons for this. Snakebite envenoming mainly occurs in the poorest regions of the world (Harrison et al., 2009) and the available data are usually based on incomplete hospital returns or central databases (Kasturiratne et al., 2008). Snakebites are often underreported because many victims may seek traditional treatments, either due to preference or inadequate or absent allopathic treatment facilities (Pugh et al., 1980; Snow et al., 1994; Rahman et al., 2010; Ediriweera et al., 2017). Furthermore, there is rarely, if ever, routine follow-up of snakebite victims who are discharged from hospital after the acute complications of envenoming have resolved and, with loss of further contact, the allopathic system fails to detect possible longer-term disabilities and their consequences.

In Asian, African and Latin American countries, there are many studies which report that health workers lack sufficient knowledge and confidence in snakebite management (Fung et al., 2009; Sapkota et al., 2020; Inthanomchanh et al., 2017; Gajbhive et al., 2019). The problem stems from deficiencies in the training of these professionals in their medical or nursing courses (Inthanomchanh et al., 2017; Kharusha et al., 2020). Chronic disability following snakebite is more likely to occur, both, where there is poor access to healthcare and in situations where management of the bite is inadequate. In such settings follow-up of victims is extremely unlikely to occur.

While improved medical management has the potential to reduce chronic physical disability, for example, reduce the rate of limb amputations or severe disfigurement, psychological disability following a snakebite may yet occur (Williams et al., 2011). Adverse physical effects of envenoming are related to the necrotoxic, neurotoxic and hematotoxic damage caused by venom components, but the mechanisms by which snake envenoming causes psychological disability has not been explored.

* Corresponding author. Department of Medicine, Faculty of Medicine, University of Kelaniya, Ragama, 11010, Sri Lanka. *E-mail address: janakadesilva@kln.ac.lk* (H. Janaka de Silva).

https://doi.org/10.1016/j.toxcx.2021.100074

Received 27 April 2021; Received in revised form 29 June 2021; Accepted 7 July 2021 Available online 17 July 2021 2590-1710/© 2021 The Authors. Published by Elsevier Ltd. This is an open access article under the CC BY-NC-ND license (http://creativecommons.org/licenses/by-nc-nd/4.0/).







Although the allopathic system, in general, loses contact with snakebite victims after their discharge from hospital, some survivors can, and do, continue to seek help from traditional healers who are easy to access and offer them social and psychological support which takes into account the religious and cultural beliefs of local communities. Research on chronic disability following snakebite may, therefore, benefit from the inclusion of traditional healers (Stienstra et al., 2021).

In this paper we review the available published literature on chronic physical, mental and psycho-social disability and economic burden of snakebite.

2. Methods

2.1. The search strategy

This review was conducted according to the PRISMA 2020 statement for reporting systematic reviews (Page et al., 2021). To identify original research papers published on chronic health effects of snakebite, we searched PubMed, Scopus and EBSCOhost databases using the terms "snake bite" OR "snakebite" AND "health effects" OR "morbidity" OR "disability" OR "sequelae" OR "consequences" AND "long term" OR "chronic" OR "delayed". This search resulted in 1247 research papers. 829 remained after duplicates were merged. Of these, 229 were book or book sections. Remaining 600 journal articles and thesis were screened using the abstract and 41 and 75 were excluded due to being animal studies and reviews, respectively. The remaining 484 publications were screened for relevance and content. PubMed, EBSCOhost and Scopus databases and the specific journals websites were used to retrieve the full papers. 472 full papers and 12 abstracts were retrieved and reviewed. 59 papers contained data on chronic health effects of snakebite (Fig. 1). Health outcomes prevalent at the time of discharge from the hospital and reported as persistent at least 4 weeks after discharge and outcomes attributed to the index snakebite that occur after discharge from the hospital and persist for a minimum of 4 weeks from discharge were considered.

We conducted a separate search in PubMed, EBSCOhost and Scopus (limited to subject areas: Medicine and Economics, Econometrics and Finance) databases using the terms "snake bite" OR "snakebite" AND "economic" OR "cost" OR "expenditure" OR "burden". This search resulted in 1855 scientific publications. 1523 remained after duplicates were merged. 96 book chapters and book sections were excluded. Remaining 1427 papers were evaluated for relevance through screening the abstract. This resulted in identifying 325 potentially relevant publications. 318 full papers and 7 abstracts were reviewed to identify 15 papers describing the out-of-pocket expenditure or the cost of snakebite for the health system at hospital, country or regional level (Fig. 2).

3. Results

We reviewed 59 original research papers to identify information on chronic health effects of snakebite and 15 papers that dealt with its cost.

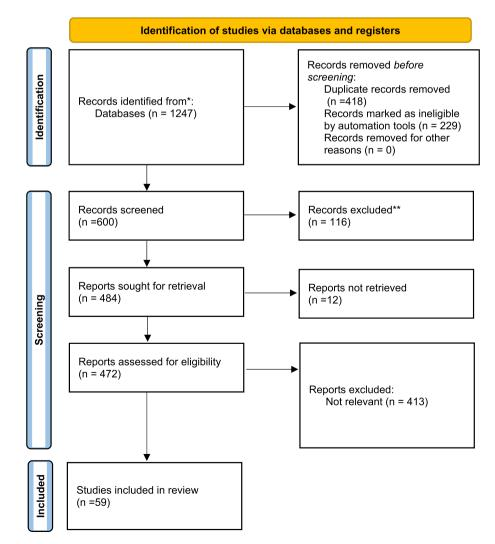

Fig. 1. PRISMA 2020 flow diagram for reviewing the chronic health effects of snakebite.

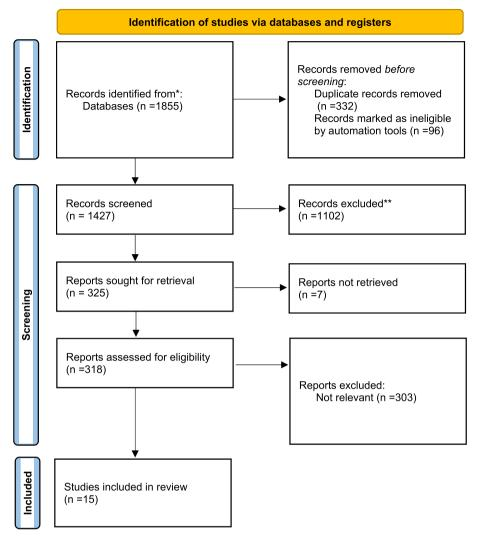

Fig. 2. PRISMA 2020 flow diagram for reviewing the cost of snakebite.

3.1. Chronic health effects of snakebite

Chronic or long-term health effects of snakebite has many definitions in the available literature. They include, any condition related to snakebite that required follow-up after discharge from hospital, conditions that last or appear more than six weeks following envenoming, or health problems that had occurred immediately or within 4 weeks of the bite and had persisted for more than 3 months (Williams et al., 2011; Jayawardana et al., 2018; Waiddyanatha et al., 2019; Brenes-Chacon et al., 2020).

Chronic physical health effects of snakebite can be broadly classified into dermatological, musculoskeletal, neurological, renal and endocrine conditions. Chronic psychological health effects include a broad group of mental health problems. These are summarized in (Table 1).

3.2. Chronic physical health effects

Skin blistering after snakebite envenoming often results in the development of necrotic lesions which are difficult to treat, especially in the context of poorly resourced health care facilities in areas where snakebite is common, where surgical expertise and antibiotics are in short supply and hospital conditions favour secondary infection. Chronic non-healing ulcers and persistent or recurrent blisters at the bite site, though rare, are the most commonly reported dermatological conditions (Jayawardana et al., 2016; Jayawardana et al., 2018).

Hypertrophic scars, which may cause contractures leading to disfigurement and functional limitations even requiring reconstructive surgery, and hyper-pigmentation and discolouration of skin in the affected part of the body, have also been commonly reported. Excessive hair loss has also been reported rarely. Musculo-skeletal disabilities are the commonest chronic condition associated with snakebite. Weakness, functional limitation and deformities of the affected limbs due to muscle dystrophy are commonly reported (Caiaffa et al., 1994; Jayawardana et al., 2016; Rodríguez and Gutiérrez, 2019). Tissue necrosis leading to amputation of parts of the affected limb is the most severe and debilitating chronic condition associated with snakebite globally [Kidmas et al., 2004; Tsai et al., 2017]. There does not seem to be consistency in the use of surgical techniques emphasizing the need for standardization (Sachett et al., 2020b).

A migraine-like syndrome characterized by headache, blurred vision, nausea and dizziness has been described (Jayawardana et al., 2018). Other neurological conditions with long-lasting impact such as visual and hearing impairment, paresthesia at the bite site, and persistence of hemiparesis or hemiplegia due to cerebrovascular events at the time of acute envenoming have also been reported (Spano et al., 2014; Jayawardana et al., 2018). Chronic renal failure requiring haemodialysis has been reported in some victims of snakebite who had developed acute kidney injury following the bite (Naqvi, 2016; Pucca et al., 2020). Establishing causality is challenging as most of these reports provide no information regarding the victims' renal function prior to envenoming,

lo	Authors	Location	Long term health effects		
			Physical	Psychological	
	Caiaffa et al. (1994)	Southeast Brazil	Muscle contracturesAmputationsChronic renal failure	Not reported	
	Sharma et al. (2004)	South Eastern Nepal	 Scar with deformity Chronic wound 	Not reported	
	Kidmas et al., 2004	Jos, Nigeria	GangreneAmputation	Not reported	
	Bell et al. (2010) Williams et al. (2011)	Teaching Hospital, Kurunegala, Sri Lanka North Central Province, Sri Lanka	 Abnormal nerve conduction Blindness Tooth decay Body aches Headaches Tiredness Weakness. 	on Not reported • Depressive disorder • Post-traumatic stress disorder	
	Khosrojerdi and Amini	Imam Reza Hospital, Iran	Not reported	• Post-traumatic stress disorder	
,	(2013) Spano et al. (2014)	UCSF-Fresno Medical Education Program Medical Centre, Fresno Central California	 Localised pain at bite site Numbness/paraesthesiae Abnormal skin peeling and discolouration Persistent weakness of the bitten extremity 	Not reported	
;	Wijesinghe et al. (2015)	District General Hospital, Polonnaruwa, Sri Lanka	Not reported	DepressionAnxiety	
)	Habib et al. (2015)	Northeastern Nigeria	Not reported	 Post-traumatic stress disorder Impaired family/school functioning Psychological morbidity 	
0	Jayawardana et al. (2016)	Ampara, Sri Lanka	 Local pain in affected limb Swelling of affected limb Muscle wasting Chronic non-healing ulcer Chronic lump Reduced muscle power Reduced range of motion Balance impairment Abnormal gait Fixed deformities Amputation 	Not reported	
1	Naqvi (2016)	Sindh Institute of Urology and	Chronic kidney disease	Not reported	
2	Tsai et al., 2017	Transplantation, Karachi, Pakistan Chia-Yi Chang Gung Memorial Hospital in Taiwan	Necrotizing fasciitis	Not reported	
3	Islam et al., 2017	Rangamati Sadar Hospital, Rangamati, Bangladesh	 Numbness Severe asthenia Tingling Generalized pain Localised pain 	DepressionPost-traumatic stress disorderAnxiety	
4	Naik et al. (2018) Yerawar et al. (2020)	Chandigarh, India Nanded, India	Chronic pituitary failureHypopitiutarism	Not reported Not reported	
8	Proby et al. (1990) Jayawardana et al. (2018) Arias-Rodríguez and	London, UK Ampara, Sri Lanka South-eastern (Brunca region) Costa Rica	 Anterior Pituitary Faliure Migraine-like syndrome Musculoskeletal disorders Visual impairment Chronic renal failure Skin blisters at the bite site Hemiplegia Facial palsy Local paresthesia General shivering Chronic non healing ulcer Hearing loss Excessive hair loss Lassitude with body aches Abdominal colic Chest tightness Wheezing Receding gums Functional limitation of affected limb 	Not reported • Psychological distress • Anxiety	
.9	Gutiérrez (2020)	National Children's Hospital in Costa Rica	AmputationHypertrophic scars needing skin graft	 Depression Post-traumatic stress disorder Not reported 	
,	Brenes-Chacon et al. (2020)	national children o mospital in costa Alta	Fypertopine scars needing skin graftFunctional limitation of affected limbDeformity	Not reported	

Table 1 (continued)

	Authors	Location	Long term health effects			
			Physical	Psychological		
			-	1 of chorogreat		
0	Sachatt at al. (2020a)	Provil	 Amputation Disability in mobility	- Door cognition		
0	Sachett et al. (2020a)	Brazil	• Disability in mobility	Poor cognitionDisability in self-care, getting along, impact		
				in life activities, participating in society		
1	Pucca et al. (2020)	Las Claritas Bolívar, Venezuela	Chronic Kidney Disease	Not reported		
2	Pulimaddi et al. (2017)	India	Chronic Kidney Disease	Not reported		
3	Priyamvada et al. (2019)	Puducherry, India	Chronic Kidney Disease	Not reported		
4	Alcoba et al. (2020)	Akonolinga health district, Centre Region,	Amputation of distal phalanges	Subjective psychological trauma		
		Cameroon	Ankylosis of phalanges	5 1 5 0		
			Tingling			
			Chronic recurrent pain			
5	Kumar et al. (2018)	Malabar, North Kerala, India	 Hypopituitarism 	Not reported		
			 gangrene and amputation 			
			 Osteomyelitis 			
			 Intracranial hemorrhage and 			
			cerebrovascular accidents			
6	Brenes et al. (2018)	National Children's Hospital, Costa Rica	Chronic lymphedema,	Not reported		
_			Functional impairment			
7	Pérez-Gómez et al. (2019)	Western Brazilian Amazon	Haemorrhagic stroke	Not reported		
8	Sachett et al. (2020a)	Guajará (Amazonas state), Western Brazilian	Haemorragic stroke	Not reported		
0	Kim at al. (2021a)	Amazon Chungangan National University Hearital	Chin normaia	Not reported		
9	Kim et al. (2021a)	Chungnam National University Hospital,	Skin necrosisRhabdomyolysis	Not reported		
0	van Oirschot et al. (2021)	Daejeon, Korea Kajiado and Kilifi counties. Kenya	 Pain and numbness 	Not reported		
0	Van Onschot et al. (2021)	Kajiado and Kinn counties. Kenya	 Weakness or paralysis of the bitten area 	Not reported		
			 Scarring 			
			Amputation or permanent disability			
			Recurrent swelling			
			Recurrent wounds			
			Dizziness			
			 Sleeping and breathing problems 			
			 Functional disability 			
1	Kularatne (2002)	Anuradhapura, Sri Lanka	 Nerve conduction defects 			
			 Sensory loss at the site of bite 			
			 Bilateral ulnar nerve palsy with wasting 			
			of small muscles of the hands			
			 Sensory motor neuropathy 			
			 Cerebella ataxia 			
2	Corneille et al. (2006)	Texas, USA	 Amputation 	Not reported		
3	Yates et al. (2010)	Meserani, Tanzania	Amputation	Not reported		
4	Herath et al. (2012)	Kandy, Sri Lanka	Chronic Kidney Faliure	Not reported		
5	Namal Rathnayaka et al.,	Sri Lanka	 Chronic Kidney disease 	Not reported		
	2020 Seneviratne and		Desight and some male as	Not see a stal		
86		Ratnapura and Polonnaruwa, Sri Lanka	 Peripheral sensory loss 	Not reported		
57	Dissanayake (2002)	Diverbelor Turkey	- Amputation	Not reported		
8	Elbey et al. (2017) Weinstein et al. (2018)	Diyarbakır, Turkey Australia	 Amputation Amputation	Not reported Not reported		
9	Zeng et al. (2019)	Chongqing, P.R. China	Skin necrosis	Not reported		
<i>.</i>	Zeng et al. (2015)	Chongquing, 1.1.C. Chinia	Rhabdomyolysis	Not reported		
0	Halilu et al. (2019)	Sub-Saharan Africa	PTSD	Not reported		
0	minu et in. (2019)	Sub Sullaran Alfred	Amputations	Not reported		
1	Gerardo et al. (2019)	Southeastern United States	Functional disability	Not reported		
2	Banerjee et al. (2019)	India	Cerebella ataxia	Not reported		
	Lizarazo et al. (2020)	Catatumbo, Colombia	Cerebral hemorrhage	Not reported		
3		Kalubowila, Sri Lanka	Gangreen leading to amputation	Not reported		
	Srirangan et al. (2020)	Kalubowila, 511 Laika		*		
	Srirangan et al. (2020)	Kalubowila, Sil Laika	CRF			
14				 Posttraumatic stress disorder 		
4	Srirangan et al. (2020) Habib et al. (2021)	North-eastern Nigeria	• CRF Not reported	Posttraumatic stress disorderPoor QoL in psychological and social		
4				 Posttraumatic stress disorder Poor QoL in psychological and social domains 		
4				Poor QoL in psychological and social		
4				Poor QoL in psychological and social domains		
4 5			Not reported Fasciotomy related long term morbidity 	 Poor QoL in psychological and social domains Impaired family/school functioning 		
4 5 6	Habib et al. (2021)	North-eastern Nigeria	Not reported	 Poor QoL in psychological and social domains Impaired family/school functioning Psychological morbidity 		
4 5 6 7 8	Habib et al. (2021) Kazemi et al. (2021) Jelinek et al. (1998) Chroni et al. (2005)	North-eastern Nigeria Iran	 Not reported Fasciotomy related long term morbidity Renal insufficiency Neuropathy 	 Poor QoL in psychological and social domains Impaired family/school functioning Psychological morbidity Not reported Not reported Not reported Not reported 		
4 5 6 7 8	Habib et al. (2021) Kazemi et al. (2021) Jelinek et al. (1998) Chroni et al. (2005) Sinha et al. (2009)	North-eastern Nigeria Iran Nedlands, Western Australia	Not reported • Fasciotomy related long term morbidity • Renal insufficiency • Neuropathy • Chronic Kidney Disease	 Poor QoL in psychological and social domains Impaired family/school functioning Psychological morbidity Not reported Not reported Not reported Not reported Not reported 		
14 15 16 17 18 19	Habib et al. (2021) Kazemi et al. (2021) Jelinek et al. (1998) Chroni et al. (2005)	North-eastern Nigeria Iran Nedlands, Western Australia Rion-Patras, Greece	Not reported • Fasciotomy related long term morbidity • Renal insufficiency • Neuropathy • Chronic Kidney Disease • Chronic Kidney Disease	 Poor QoL in psychological and social domains Impaired family/school functioning Psychological morbidity Not reported Not reported Not reported Not reported 		
13 14 15 15 16 17 18 19 50	Habib et al. (2021) Kazemi et al. (2021) Jelinek et al. (1998) Chroni et al. (2005) Sinha et al. (2009) Golay et al. (2014)	North-eastern Nigeria Iran Nedlands, Western Australia Rion-Patras, Greece Kolkata, India	Not reported • Fasciotomy related long term morbidity • Renal insufficiency • Neuropathy • Chronic Kidney Disease • Chronic Kidney Disease • Hypopituitarism	 Poor QoL in psychological and social domains Impaired family/school functioning Psychological morbidity Not reported 		
14 15 16 17 18 19 50	Habib et al. (2021) Kazemi et al. (2021) Jelinek et al. (1998) Chroni et al. (2005) Sinha et al. (2009)	North-eastern Nigeria Iran Nedlands, Western Australia Rion-Patras, Greece Kolkata, India	Not reported • Fasciotomy related long term morbidity • Renal insufficiency • Neuropathy • Chronic Kidney Disease • Chronic Kidney Disease • Hypopituitarism • Chronic renal failure	 Poor QoL in psychological and social domains Impaired family/school functioning Psychological morbidity Not reported Not reported Not reported Not reported Not reported 		
4 5 6 7 8 9 0	Habib et al. (2021) Kazemi et al. (2021) Jelinek et al. (1998) Chroni et al. (2005) Sinha et al. (2009) Golay et al. (2014)	North-eastern Nigeria Iran Nedlands, Western Australia Rion-Patras, Greece Kolkata, India West Bengal, India	Not reported • Fasciotomy related long term morbidity • Renal insufficiency • Neuropathy • Chronic Kidney Disease • Chronic Kidney Disease • Hypopituitarism • Chronic renal failure • Chronically infected bite site wound	 Poor QoL in psychological and social domains Impaired family/school functioning Psychological morbidity Not reported 		
4 5 6 7 8 9 0	Habib et al. (2021) Kazemi et al. (2021) Jelinek et al. (1998) Chroni et al. (2005) Sinha et al. (2009) Golay et al. (2014)	North-eastern Nigeria Iran Nedlands, Western Australia Rion-Patras, Greece Kolkata, India West Bengal, India	Not reported • Fasciotomy related long term morbidity • Renal insufficiency • Neuropathy • Chronic Kidney Disease • Chronic Kidney Disease • Hypopituitarism • Chronic renal failure • Chronically infected bite site wound • Hypopituitarism	 Poor QoL in psychological and social domains Impaired family/school functioning Psychological morbidity Not reported 		
4 5 6 7 8 9 0	Habib et al. (2021) Kazemi et al. (2021) Jelinek et al. (1998) Chroni et al. (2005) Sinha et al. (2009) Golay et al. (2014) Mahmood et al. (2018)	North-eastern Nigeria Iran Nedlands, Western Australia Rion-Patras, Greece Kolkata, India West Bengal, India Mandalay Division, Myanmar	Not reported • Fasciotomy related long term morbidity • Renal insufficiency • Neuropathy • Chronic Kidney Disease • Chronic Kidney Disease • Hypopituitarism • Chronic renal failure • Chronically infected bite site wound • Hypopituitarism • Loss of a limb from amputation	 Poor QoL in psychological and social domains Impaired family/school functioning Psychological morbidity Not reported 		
4 5 6 7 8 9 0 1 2	Habib et al. (2021) Kazemi et al. (2021) Jelinek et al. (1998) Chroni et al. (2005) Sinha et al. (2009) Golay et al. (2014) Mahmood et al. (2018) Lee and Yao (2010)	North-eastern Nigeria Iran Nedlands, Western Australia Rion-Patras, Greece Kolkata, India West Bengal, India Mandalay Division, Myanmar Arizona, USA	Not reported • Fasciotomy related long term morbidity • Renal insufficiency • Neuropathy • Chronic Kidney Disease • Chronic Kidney Disease • Hypopituitarism • Chronic renal failure • Chronically infected bite site wound • Hypopituitarism • Loss of a limb from amputation • Stenosing flexor tenosynovitis	 Poor QoL in psychological and social domains Impaired family/school functioning Psychological morbidity Not reported 		
14 15 16 17 18 19	Habib et al. (2021) Kazemi et al. (2021) Jelinek et al. (1998) Chroni et al. (2005) Sinha et al. (2009) Golay et al. (2014) Mahmood et al. (2018)	North-eastern Nigeria Iran Nedlands, Western Australia Rion-Patras, Greece Kolkata, India West Bengal, India Mandalay Division, Myanmar	Not reported • Fasciotomy related long term morbidity • Renal insufficiency • Neuropathy • Chronic Kidney Disease • Chronic Kidney Disease • Hypopituitarism • Chronic renal failure • Chronically infected bite site wound • Hypopituitarism • Loss of a limb from amputation	 Poor QoL in psychological and social domains Impaired family/school functioning Psychological morbidity Not reported 		

Table 1 (continued)

No	Authors	Location	Long term health effects					
			Physical	Psychological				
55	Dhabhar et al. (2021)	India	B/L axonopathic Optic neuritis	Not reported				
56	Pérez-Gómez et al. (2019)	Western Brazilian Amazon	 Haemorrhagic stroke 	Not reported				
			 Temporal hemianopsia 	-				
			Headache					
			 Tissue necrosis 					
			 Retinal haemorrhages 					
			Skin ulcers					
			 Visual defects 					
			 Hemipareisis 					
57	Abraham et al. (2020)	Kerala, India	 Muscle and joint weakness 	Not reported				
58	KIm et al. (2021b)"	Republic of Korea	 Local tisssue necrosis 					
		-	 Scarring 	-				
59	Gupta et al. (2021)	Delhi, India	 Neuromuscular weakness 	Not reported				

and therefore the problem is neglected. Hypopituitarism and resulting disturbances in related hormones has been reported in snakebite victims lasting for many years after the bite (Naik et al., 2018).

3.3. Delayed psychological effects

Delayed psychological effects following snakebite have been poorly investigated. Depressive symptoms and post-traumatic stress disorder are the most common psychological conditions reported following snakebite (Khosrojerdi and Amini, 2013; Williams et al., 2011). Non-specific somatic manifestations of psychological problems resulting from the experience of snakebite, which may be related to socio-cultural beliefs that promote a sick role are also described in the literature (Rodríguez and Gutiérrez, 2019; Alcoba et al., 2020).

3.4. Cost of snakebite

The estimations of the cost of snakebite in the literature are summarized in Table 2.

The available estimates cover health system costs and out-of-pocket expenditure of snakebite (Hasan et al., 2012), and the burden of snakebite (Habib et al., 2015). The cost per death averted has been estimated for 16 countries in West Africa (Hamza et al., 2016). Using data on mortality and amputations, the total burden of snakebite in West Africa has been estimated at 320,000 DALYs (95% CI: 248,000–403,000 DALYs) per year with Nigeria accounting for 43% of the burden (Habib et al., 2015).

In Cameroon, the relatively expensive prices of AVS ranging from US \$20–75 are unaffordable for households of the most vulnerable communities (Tochie, 2017). Clinical protocols developed for standardization of antivenom use has been effective for reducing the cost of care, by reducing the number of vials used and the length of hospital stay, with no significant difference in complication rates (Ghosh et al., 2008; Weant et al., 2012). However, in many regions in Africa, including Cameroon, the antivenoms have not been tested for effectiveness, and the efficacy of the antivenoms used is questionable. This issue needs to be addressed as a priority (Potet et al., 2019).

Regional variations in the cost of care and the disease burden have been described within the most affected countries and across regions over the last 20 years (Kasturiratne et al., 2005; Habib et al., 2015; Curran-Sills and Kroeker, 2018).

4. Discussion

Snakebite is a debilitating condition both from a health and economic perspective (Habib and Brown, 2018). As the condition is most prevalent in the most vulnerable populations living in low-income countries and, in addition to development of adverse chronic health effects, the extra cost incurred by a snakebite may have a devastating economic impact on the victims and their families (Harrison et al., 2009). In this paper, we reviewed the available literature on the chronic health effects and costs of snakebite envenoming.

Chronic health effects of snakebite, though likely to be commoner than reports indicate, have received limited attention in the snakebite literature. The wide variation in the definition of "chronic health effects" in relation to their point of appearance and duration, indicates the lack of a systematic approach to defining and describing this very important aspect of snakebite (Williams et al., 2011; Jayawardana et al., 2018; Waiddyanatha et al., 2019; Brenes-Chacon et al., 2020). Screening and detection of chronic disability related to snakebite would require at least one out-patient follow-up visit after victims are discharged from hospital. The development of a set of patient-centred outcomes, based on the available evidence and expert consensus, would make the assessment for chronic disability and its management more systematic and meaningful.

The reported chronic physical health effects of snakebite can be largely attributed to delayed or lack of access to appropriate treatment, and inappropriate or sub-optimal treatment within health facilities due to limited resources or poor quality of care. Although "400,000 disabilities caused by snakebites each year worldwide" is often cited in the recent literature, how this number was arrived at or details regarding the severity, offending species and which regions are worst affected are sparse.

The most commonly reported is musculoskeletal disability. Persistent limb swelling, probably the result of lymphatic or vascular injury, has been reported, especially after viper bites; 8/800 snakebites in Sri Lanka (Jayawardana et al., 2016), 19% after Malayan pit viper bites in Thailand (Wongtongkam et al., 2005). While most dermatological and musculo-skeletal damage, especially those related to venom related tissue necrosis, may lead to disfigurement, surgical interventions such as fasciotomy and amputations to treat compartment syndrome and subsequent tissue necrosis have life-long consequences with severe disability and loss of productivity (Habib et al., 2015). Doppler Ultrasound is a useful tool to evaluate swelling and exclude compartment syndrome (Ho et al., 2021) and where available, may be a promising approach to avoid unnecessary fasciotomy. Another relatively simple intervention maybe physiotherapy, which is rarely done after snakebite, but will probably significantly improve the outcome and reduce the number and severity of chronic musculoskeletal disorders. At present there does not seem to be consistency in the use of surgical techniques, and standard protocols are urgently needed.

Psychological problems may occur even after "successful" treatment of snake envenoming with AVS, and although difficult to detect without adequate follow-up, together with associated non-specific somatic manifestations, can have considerable negative social and economic impacts, for example, from loss of employment (Williams et al., 2011). A small randomized trial of a brief psychological intervention, that can be provided by non-specialist doctors, appeared to reduce psychiatric

Table 2

Table 2 Cost of snakebite reported in global literature. Unlike automator of analysis				Table 2 (continued) Health system cost of snakebite			
NO	Lopoo et al. (1998) Hasan et al. (2012)	USA Bangladesh	 US\$2450 per child treated Total expenditure of snakebite: US\$4- US\$2294 (Mean = US\$124). Mean income loss: US\$93. Expenditure for venomous snakebite: US\$231 Expenditure non- 				The cost/death averted for Guinea Bissau: US\$1997 The cost/death averted for Liberia and Sierra Leone: US \$6205 The cost/DALY averted for Benin Republic: US\$\$83 (95% Confidence Interval: US\$36-\$240)
	Saz-Parkinson et al. (2012)	Spain	venomous snakebite: US \$34 • Mean: Euro2000 per case		Kasturiratne et al.	Sri Lanka	The cost/DALY averted for Sierra-Leone: US\$281 (\$159–457). • Total number of DALYs for
	Narra et al. (2014)	33 children's Hospitals in Pediatric Health Information System, USA	 Patients receiving antivenom under observation status: US\$17665 In-patients receiving antivenom: US\$20503 		(2017)		envenoming and death: 11, 101–15,076 per year • For males 5624–7927 DALYs • For females 5477–7150
	Kasturiratne et al. (2017)	Sri Lanka	 Annual estimated health system cost: US \$10,260,651.53 Cost of anti-venom: US \$6.3 million Cost of hospital care: US \$3.9 million 				 DALYs The total DALYs (snakebites without envenoming) - 20–500 per year Total annual economic burden of snakebite: US
	Tochie (2017) Okumu et al., 2019	Cameroon JOOTRH, Kisumu	 Cost of an AVS vial: US \$67–75 or US\$20–23 The median cost of 		Quintana-Castillo et al. (2020)		\$14,097,789Cost-effectiveness ratio (CER) of treatment with
		County, Western Kenya	treating snakebite: 2652 KES (US\$26).				AV for each death avoided: US\$1253
	Magalhães et al. (2020)	Brazilian Amazon	 Health system cost: US \$3.115.861,28. The total cost: US\$8 million in 2015 				 Cost-effectiveness ratio (CER) of treatment with AV per DALY avoided US \$51
	Benabdellah et al. (2020)	Children's University Hospital of Rabat, Morocco	 The average direct medical costs: US\$127/ child The average direct non- medical costs: US\$30/ child 		Magalhães et al. (2020)	Brazilian Amazon	 The estimated cost due to premature death: US \$3031 300.38. The cost attributed to the loss of productivity: US \$1539 518.62.
	Khan et al. (2020)	Saudi Arabia	Direct healthcare cost per snakebite patient by severity category • Mild: SAR 15,005 (Mean = SAR 3750) • Moderate: SAR 87,707 (Mean = SAR 82,707 (Mean = SAR 29,444) • Severe: SAR 92,286 (Mean = SAR 46,143) • Death: SAR 43,142 (Mean = SAR 43,142) • Total: SAR 238,140 (Mean = SAR 26,460)	rity symptoms and disability related to family and social life envenoming, but not depression or post-traumatic s (Wijesinghe et al., 2015). More research is require culturally-appropriate interventions for those affect focusing on post-traumatic stress disorder and depres snakebite.			t-traumatic stress disorder th is required to develop those affected, especially r and depression following per of studies reporting eco- n years (after 2010). Out of
	ehold cost of snakebite				-		lies (Vaiyapuri et al., 2013;
No	Author Sharma et al.	Location South eastern Nepal	CostHousehold cost: US\$69				020). Hospital based studies ingle episode of snakebite.
	(2004) Vaiyapuri et al. (2013)	Tamil Nadu, India	 (SD = 100) The direct cost (transport and medical expenses): Rs.0–350,000 (£4858). 	Altho world	ugh there are wide	e variations in the c ment protocols may	ost across the regions of the y help to reduce the cost of s that may lead to chronic
	Kasturiratne et al. (2017)	Sri Lanka	 National direct out-of- pocket expenditure for snakebite: US\$1,981,699 	disab on t	ility (<mark>Ghosh et al.,</mark> he economic b	2008; Weant et al., 2 urden of snakeb	2012). National level studies ite and studies on the
	Magalhães et al. (2020)	Brazilian Amazon	• Cost from the patient's perspective: US\$268 914.18.	lem c	of limited availabi	lity of AVS and the	have highlighted the prob- financial burden placed on non, due to the cost of AVS.
Burd No	en of snakebite Author	Location	Cost				ed access to anti-venom are
	Habib et al. (2015)	Nigeria	 The cost/death averted: \$2330.16 The cost/DALY averted: \$99.61 (discounted) and 	enver muni	noming. These car ties. Health system	n adversely impact ns need to be more	c disability due to snakebite the economy of poor com- responsive to the needs and developing a more holistic
	Hamza et al. (2016)	West Africa	\$56.88 (undiscounted)		-	-	t of the acute manifestations ether with management of

chronic health effects, both physical and psychological. Chronic health effects of snakebite and the economic cost of snakebite are inter-related and are a part of a vicious poverty cycle that deserves the highest attention of snakebite researchers, administrators and policy makers.

Author contributions

AK: conceptualization, literature survey, writing the first draft, revision of the manuscript. DGL: conceptualization, revision of the manuscript. HJdeS: conceptualization, writing the first draft, revision of the manuscript. All three authors approved the final version of the manuscript.

Ethical Statement

"Chronic health effects and cost of snakebite":

- 1) This material is the authors' own original work, which has not been previously published elsewhere.
- 2) The paper is not currently being considered for publication elsewhere.
- 3) The paper reflects the authors' own research and analysis in a truthful and complete manner.
- 4) The paper properly credits the meaningful contributions of coauthors and co-researchers.
- 5) The results are appropriately placed in the context of prior and existing research.
- 6) All sources used are properly disclosed (correct citation). Literally copying of text must be indicated as such by using quotation marks and giving proper reference.
- 7) All authors have been personally and actively involved in substantial work leading to the paper, and will take public responsibility for its content.

The violation of the Ethical Statement rules may result in severe consequences.

To verify originality, your article may be checked by the originality detection software iThenticate. See also http://www.elsevier.com/edit ors/plagdetect.

I agree with the above statements and declare that this submission follows the policies of Toxicon as outlined in the Guide for Authors and in the Ethical Statement.

Declaration of competing interest

All three authors have no conflict of interests to declare.

References

- Abraham, S.V., Hakkeem, B., Mathew, D., Rafi, A.M., Poomali, A., Thomas, J., Kassyap, C.K., 2020. Hematotoxic snakebite victim with trauma: the role of guided transfusion, rotational thromboelastometry, and tranexamic acid. Wilderness Environ. Med. 31 (4), 470–481. https://doi.org/10.1016/j.wem.2020.08.003.
- Alcoba, G., Chabloz, M., Eyong, J., Wanda, F., Ochoa, C., Comte, E., Nkwescheu, A., Chappuis, F., 2020. Snakebite epidemiology and health-seeking behavior in Akonolinga health district, Cameroon: cross-sectional study. PLoS Neglected Trop. Dis. 14 (6), e0008334 https://doi.org/10.1371/journal.pntd.0008334.
- Arias-Rodríguez, J., Gutiérrez, J.M., 2020. Circumstances and consequences of snakebite envenomings: a qualitative study in south-eastern Costa Rica. Toxins 12 (1), 45, 10.3390/toxins12010045. PMID: 31940786; PMCID: PMC7020421.
- Banerjee, S., Pipliwal, P.S., Joshi, S., Goyal, P., Sharma, M., Sharma, A., 2019. Cerebellar ataxia: a rare manifestation of snake envenomation. J. Indian Med. Assoc. 117, 28–29. 06.
- Bell, D.J., Wijegunasinghe, D., Samarakoon, S., Palipana, H., Gunasekera, S., de Silva, H. A., Lalloo, D.G., Ranawaka, U.K., de Silva, H.J., 2010. Neurophysiological findings in patients 1 year after snake bite induced neurotoxicity in Sri Lanka. Trans. R. Soc. Trop. Med. Hyr. 104 (5): 321-326. https://doi.org/10.1016/j.trstmb.2009.12.003
- Trop. Med. Hyg. 104 (5), 351–356. https://doi.org/10.1016/j.trstmh.2009.12.003.
 Benabdellah, F.Z., Soulaymani, A., Mokhtari, A., et al., 2020. Economic evaluation of the direct cost resulting from childhood poisoning in Morocco: micro-costing analysis. Arch. Publ. Health 78, 59. https://doi.org/10.1186/s13690-020-00440-z.

- Bonasso, P., Lucke-Wold, B., Jacob, G., 2015. Osteonecrosis of interphalangeal joint of thumb two months after rattlesnake bite. Hand Surg. 330–332, 10.1142/ S021881041572017X.
- Brenes, H., Herrera, M.L., Ávila-Aguero, M.L., 2018. Chromoblastomycosis caused by phialophora verrucosa in a Costa Rican child with skin sequelae due to snake bite. Cureus 10 (11), e3574. https://doi.org/10.7759/cureus.3574.
- Brenes-Chacon, H., Gutierrez, J.M., Camacho-Badilla, K., et al., 2020. Long-term sequelae secondary to snakebite envenoming: a single centre retrospective study in a Costa Rican paediatric hospital, 2020 BMJ Paediatrics Open 4, e000735, 10.1136/ bmjpo-2020-000735.
- Caiaffa, W.T., Vlahov, D., Antunes, C.M., de Oliveira, H.R., Diniz, C.R., 1994. Snake bite and antivenom complications in Belo Horizonte, Brazil. Trans. R. Soc. Trop. Med. Hyg. 88 (1), 81–85. https://doi.org/10.1016/0035-9203(94)90511-8.
- Chroni, E., Papapetropoulos, S., Argyriou, A.A., Papapetropoulos, T., 2005. A case of fatal progressive neuropathy. Delayed consequence of multiple bites of a nonvenomous snake? Clin. Neurol. Neurosurg. 108 (1), 45–47. https://doi.org/10.1016/ j.clineuro.2004.10.010.
- Corneille, M.G., Larson, S., Stewart, R.M., Dent, D., Myers, J.G., Lopez, P.P., McFarland, M.J., Cohn, S.M., 2006. A large single-center experience with treatment of patients with crotalid envenomations: outcomes with and evolution of antivenin therapy. Am. J. Surg. 192 (6), 848–852. https://doi.org/10.1016/j. amisurg.2006.08.056.
- Curran-Sills, G., Kroeker, J., 2018. Venomous snakebites in Canada: a national review of patient epidemiology and antivenom usage. Wilderness Environ. Med. 29 (4), 437–445. https://doi.org/10.1016/j.wem.2018.06.005.
- Dhabhar, J., Mehta, V., Desai, N., 2021. Optic neuritis after a snakebite: a diagnostic dilemma. Ochsner J. 21 (1), 90–92. https://doi.org/10.31486/toj.19.0014.
- Ediriweera, D.S., Kasturiratne, A., Pathmeswaran, A., Gunawardena, N.K., Jayamanne, S. F., Lalloo, D.G., et al., 2017. Health seeking behavior following snakebites in Sri Lanka: results of an island wide community based survey. PLoS Neglected Trop. Dis. 11, e0006073.
- Elbey, B., Baykal, B., Yazgan, Ü.C., Zengin, Y., 2017. The prognostic value of the neutrophil/lymphocyte ratio in patients with snake bites for clinical outcomes and complications. Saudi J. Biol. Sci. 24 (2), 362–366. https://doi.org/10.1016/j. sjbs.2015.10.002.
- Gelman, D., Bates, T., Nuelle, J.A.V., 2021. Septic arthritis of the proximal interphalangeal joint after rattlesnake bite. J Hand Surg Am. S0363- 5023 (21). https://doi.org/10.1016/j.jhsa.2021.04.004, 00209-4.
- Gerardo, C.J., Vissoci, J.R.N., de Oliveira, L.P., Anderson, V.E., Quackenbush, E., Lewis, B., Rose, S.R., Greene, S., Toschlog, E.A., Charlton, N.P., Mullins, M.E., Schwartz, R., Denning, D., Sharma, K., Kleinschmidt, K., Bush, S.P., Brandehoff, N.P., Lavonas, E.J., 2019. The validity, reliability and minimal clinically important difference of the patient specific functional scale in snake envenomation. PloS One 14 (3), e0213077, 10.1371/journal.pone.0213077. PMID: 30835744; PMCID: PMC6400437.
- Ghosh, S., Maisnam, I., Murmu, B.K., Mitra, P.K., Roy, A., Simpson, I.D., 2008. A locally developed snakebite management protocol significantly reduces overall anti snake venom utilization in West Bengal, India. Wilderness Environ. Med. (4), 267–274. https://doi.org/10.1580/08-WEME-OR-219.1.
- Golay, V., Roychowdhary, A., Dasgupta, S., Pandey, R., 2014. Hypopituitarism in patients with vasculotoxic snake bite envenomation related acute kidney injury: a prospective study on the prevalence and outcomes of this complication. Pituitary 17 (2), 125–131. https://doi.org/10.1007/s11102-013-0477-1.
 Gupta, A., Smilie, C., Bhaskar, V., Batra, P., 2021. Unusually prolonged neuromuscular
- Gupta, A., Smilie, C., Bhaskar, V., Batra, P., 2021. Unusually prolonged neuromuscular weakness caused by krait (Bungarus caeruleus) bite: two case reports. Toxicon 193, 1–3. https://doi.org/10.1016/j.toxicon.2021.01.011.
- Habib, A.G., Brown, N.I., 2018. The snakebite problem and antivenom crisis from a health-economic perspective. Toxicon 150, 115–123, 10.1016/j. toxicon.2018.05.009.
- Habib, A.G., Kuznik, A., Hamza, M., Abdullahi, M.I., Chedi, B.A., Chippaux, J.-P., et al., 2015. Snakebite is under appreciated: appraisal of burden from West Africa. PLoS Neglected Trop. Dis. 9 (9), e0004088 https://doi.org/10.1371/journal. pntd.0004088.
- Habib, Z.G., Salihu, A.S., Hamza, M., Yakasai, A.M., Iliyasu, G., Yola, I.M., Gudaji, M.I., Abubakar, S.B., Habib, A.G., 2021. Posttraumatic stress disorder and psycho-social impairment following snakebite in Northeastern Nigeria. Int. J. Psychiatr. Med. 56 (2), 97–115, 10.1177/0091217420913400. Epub 2020 Mar 26. PMID: 32216497.
- Halilu, S., Iliyasu, G., Hamza, M., Chippaux, J.P., Kuznik, A., Habib, A.G., 2019. Snakebite burden in Sub-Saharan Africa: estimates from 41 countries. Toxicon 159, 1–4. https://doi.org/10.1016/j.toxicon.2018.12.002. Epub 2018 Dec 27. PMID: 30594637.
- Hamza, M., Idris, M.A., Maiyaki, M.B., LamordeM, Chippaux, J.-P., Warrell, D.A., et al., 2016. Cost-effectiveness of antivenoms for snakebite envenoming in 16 countries in West Africa. PLoSNegl Trop Dis 10 (3), e0004568. https://doi.org/10.1371/journal. pntd.0004568.
- Hansdak, S.G., Lallar, K.S., Pokharel, P., Shyangwa, P., Karki, P., Koirala, S., 1998.
- A clinico-epidemiological study of snake bite in Nepal. Trop. Doct. 28, 223–226. Harrison, R.A., Hargreaves, A., Wagstaff, S.C., Faragher, B., Lalloo, D.G., 2009. Snake envenoming: a disease of poverty. PLoS Neglected Trop. Dis. 3, e569.
- Hasan, S.M.K., Basher, A., Molla, A.A., Sultana, N.K., Faiz, M.A., 2012. The impact of snake bite on household economy in Bangladesh. Trop. Doct. 42 (1), 41–43. https:// doi.org/10.1258/td.2011.110137.
- Herath, N., Wazil, A., Kularatne, S., Ratnatunga, N., Weerakoon, K., Badurdeen, S., Rajakrishna, P., Nanayakkara, N., Dharmagunawardane, D., 2012. Thrombotic microangiopathy and acute kidney injury in hump-nosed viper (Hypnale species)

A. Kasturiratne et al.

envenoming: a descriptive study in Sri Lanka. Toxicon 60 (1), 61–65. https://doi. org/10.1016/j.toxicon.2012.03.015.

- Ho, Cheng-Hsuan, Ahmad, Khaldun, Ismail, Shing-Hwa Liu, Tzeng, Yuan-Sheng, Li, Ling-Yuan, Pai, Feng-Cheng, Hong, Chia-Wei, Mao, Yan-Chiao, Chiang, Liao-Chun, Chin-Sheng, Lin, Shih-Hung, Tsai, 2021. The role of a point-of-care ultrasound protocol in facilitating clinical decisions for snakebite envenomation in Taiwan: a pilot study. Clin. Toxicol. https://doi.org/10.1080/15563650.2021.1881535.
- Jayawardana, S., Gnanathasan, A., Arambepola, C., Chang, T., 2016. Chronic musculoskeletal disabilities following snake envenoming in Sri Lanka: a populationbased study. PLoS Neglected Trop. Dis. 10 (11), e0005103, 10.1371/journal. pntd.0005103.
- Jayawardana, S., Arambepola, C., Chang, T., Gnanathasan, A., 2018. Long-term health complications following snake envenoming. J. Multidiscip. Healthc. 11, 279–285. https://doi.org/10.2147/JMDH.S126648.
- Jelinek, G.A., Rogers, I.R., Corkeron, M.A., O'Donnell, A., 1998. Severe multi-system failure following delayed presentation with tiger snake envenomation. Anaesth. Intensive Care 26 (5), 584–585, 10.1177/0310057X9802600519. PMID: 9807618.
- Kasturiratne, A., Pathmeswaran, A., Fonseka, M.M., Lalloo, D.G., Brooker, S., de Silva, H. J., 2005. Estimates of disease burden due to land-snake bite in Sri Lankan hospitals. Southeast Asian J. Trop. Med. Publ. Health 36 (3), 733–740. PMID: 16124448.
- Kasturiratne, A., Wickremasinghe, A.R., de Silva, N., Gunawardena, N.K., Pathmeswaran, A., Premaratna, R., Savioli, L., Lalloo, D.G., de Silva, H.J., 2008. The global burden of snakebite: a literature analysis and modelling based on regional estimates of envenoming and deaths. PLoS Med. 5, e218.
- Kasturiratne, A., Pathmeswaran, A., Wickremasinghe, A.R., Jayamanne, S.F., Dawson, A., Isbister, G.K., de Silva, H.J., Lalloo, D.G., 2017. The socio-economic burden of snakebite in Sri Lanka. PLoS Neglected Trop. Dis. 11 (7), e0005647 https://doi.org/ 10.1371/journal.pntd.0005647.
- Kazemi, S.M., Al-Sabi, A., Long, C., Shoulkamy, M.I., Abd El-Aziz, T.M., 2021. Case report: recent case reports of levant blunt-nosed viper Macrovipera lebetina obtusa snakebites in Iran. Am. J. Trop. Med. Hyg. 104 (5), 1870–1876. https://doi.org/ 10.4269/ajtmh.20-1640.
- Khan, A., Al-Kathiri, W.H., Balkhi, B., Samrkandi, O., Al-Khalifa, M.S., Asiri, Y., 2020. The burden of bites and stings management: experience of an academic hospital in the Kingdom of Saudi Arabia. Saudi Pharmaceut. J. 28 (8), 1049–1054. https://doi. org/10.1016/j.jsps.2020.07.004.
- Khosrojerdi, H., Amini, M., 2013. Acute and delayed stress symptoms following snakebite. Asia Pac J Med Toxicol 2, 140–144.
- Kim, K.J., Min, J.H., Yoo, I., Kim, S.W., Lee, J., Ryu, S., You, Y.H., Park, J.S., Jeong, W.J., Cho, Y.C., Oh, S.K., Yn, In, Ahn, H.J., Kang, C.S., Kyung, H., Lee, B.K., Lee, D.H., Lee, D.H., 2021b. Negative pressure wound therapy for skin necrosis prevention after snakebite in the emergency department: a retrospective cohort study. Medicine (Baltim.) 100 (3), e24290. https://doi.org/10.1097/MD.00000000024290.
- Kim, T.Y., Roh, Y.I., Cha, K.C., Hwang, S.O., Jung, W.J., 2021a. Delayed splenic rupture: a rare complication of snakebites. Wilderness Environ. Med. 32 (1), 78–82. https:// doi.org/10.1016/j.wem.2020.10.004.
- Kularatne, S.A., 2002. Common krait (Bungarus caeruleus) bite in Anuradhapura, Sri Lanka: a prospective clinical study, 1996-98. Postgrad. Med. 78 (919), 276–280. https://doi.org/10.1136/pmj.78.919.276.
- Kumar, K.S., Narayanan, S., Udayabhaskaran, V., Thulaseedharan, N.K., 2018. Clinical and epidemiologic profile and predictors of outcome of poisonous snake bites - an analysis of 1,500 cases from a tertiary care center in Malabar, North Kerala, India. Int. J. Gen. Med. 11, 209–216, 10.2147/IJGM.S136153.
- Lee, L., Yao, J., 2010. Stenosing flexor tenosynovitis following a rattlesnake bite. Orthopedics 33 (7), 515, 10.3928/01477447-20100526-20. PMID: 20608624.
- Lizarazo, J., Patiño, R., Lizarazo, D., Osorio, G., 2020. Fatal brain hemorrhage after Bothrops asper bite in the Catatumbo region of Colombia. Biomedica 40 (4), 609–615. English, Spanish. doi: 10.7705/biomedica.5181. PMID: 33275340; PMCID: PMC7808782.
- Lopoo, J.B., Bealer, J.F., Mantor, P.C., Tuggle, D.W., 1998. Treating the snakebitten child in North America: a study of pit viper bites. J. Pediatr. Surg. 33 (11), 1593–1595. https://doi.org/10.1016/s0022-3468(98)90587-5.
- Magalhães, S.F.V., Peixoto, H.M., de Almeida Gonçalves Sachett, J., Oliveira, S.S., Alves, E.C., Dos Santos Ibiapina, H.N., Monteiro, W.M., de Oliveira, M.R.F., 2020. Snakebite envenomation in the Brazilian Amazon: a cost-of-illness study. Trans. R. Soc. Trop. Med. Hyg. 114 (9), 635–642. https://doi.org/10.1093/trstmh/traa005.
- Mahmood, M.A., Halliday, D., Cumming, R., Thwin, K.T., Kyaw, M.M.Z., White, J., Alfred, S., Warrell, D., Bacon, D., Naing, W., Thein, M.M., Chit, N.N., Serhal, S., Peh, C.A., 2018. Snakebite incidence in two townships in Mandalay Division, Myanmar. PLoS Neglected Trop. Dis. 12 (7), e0006643, 10.1371/journal. pntd.0006643.
- Naik, B.N., Bhalla, A., Sharma, N., Mokta, J., Singh, S., Gupta, P., Rai, A., Subbiah, S., Bhansali, A., Dutta, P., 2018. Pituitary dysfunction in survivors of Russell's viper snake bite envenomation: a prospective study. Neurol. India 66 (5), 1351–1358. https://doi.org/10.4103/0028-3886.241378.
- Naqvi, R., 2016. Snake-bite-induced acute kidney injury. J Coll Physicians Surg Pak 26 (6), 517–520.
- Narra, A., Lie, E., Hall, M., Macy, M., Alpern, E., Shah, S.S., Osterhoudt, K.C., Fieldston, E., 2014. Resource utilization of pediatric patients exposed to venom. Hosp. Pediatr. 4 (5), 276–282, 10.1542/hpeds.2014-0010. PMID: 25318109.
- Okumu, M.O., Patel, M.N., Bhogayata, F.R., Ochola, F.O., Olweny, I.A., Onono, J.O., Gikunju, J.K., 2019. Management and cost of snakebite injuries at a teaching and referral hospital in Western Kenya, 8, 1588. https://doi.org/10.12688/ f1000research.20268.1. F1000Res.

- Page, M.J., McKenzie, J.E., Bossuyt, P.M., Boutron, I., Hoffmann, T.C., Mulrow, C.D., et al., 2021. The PRISMA 2020 statement: an updated guideline for reporting systematic reviews. BMJ 372, n71. https://doi.org/10.1136/bmj.n71.
- Pérez-Gómez, A.S., Monteiro, W.M., João, G.A.P., Sousa, J.D.B., Safe, I.P., Damian, M.M., Sachett, J.A.G., Silva, I.M.D., 2019. Hemorrhagic stroke following viper bites and delayed antivenom administration: three case reports from the Western Brazilian Amazon, 2019 Jul 18;52. e20190115 Rev. Soc. Bras. Med. Trop.. https://doi.org/ 10.1590/0037-8682-0115-2019. PMID: 31340373.
- Potet, J., Smith, J., McIver, L., 2019. Reviewing evidence of the clinical effectiveness of commercially available antivenoms in sub-Saharan Africa identifies the need for a multi-centre, multi-antivenom clinical trial. PLoS Neglected Trop. Dis. 13 (6), e0007551 https://doi.org/10.1371/journal.pntd.0007551.
- Priyamvada, P.S., Jaswanth, C., Zachariah, B., Haridasan, S., Parameswaran, S., Swaminathan, R.P., 2019. Prognosis and long-term outcomes of acute kidney injury due to snake envenomation. Clin Kidney J 13 (4), 564–570. https://doi.org/ 10.1093/ckj/sfz055.
- Proby, C, Tha-AungThet-Win, Hla-Mon, Burrin, JM, Joplin, GF, 1990. Immediate and long-term effects on hormone levels following bites by the Burmese Russell's viper. Q. J. Med. 75 (276), 399–411.
- Pucca, M.B., Franco, M.V.S., Medeiros, J.M., Oliveira, I.S., Ahmadi, S., Cerni, F.A., Zottich, U., Bassoli, B.K., Monteiro, W.M., Laustsen, A.H., 2020. Chronic kidney failure following lancehead bite envenoming: a clinical report from the Amazon region. J. Venom. Anim. Toxins Incl. Trop. Dis. 26, e20200083 https://doi.org/ 10.1590/1678-9199-JVATITD-2020-0083. PMID: 33424950; PMCID: PMC7754649.
- Pugh, R.N., Theaskston, R.D., Reid, H.A., 1980. Malumfashi Endemic Diseases Research Project, XIII. Epidemiology of human encounters with the spitting cobra, Naja nigricollis, in the Malumfashi area of northern Nigeria. Ann. Trop. Med. Parasitol. 74, 523–530.
- Pulimaddi, R., Parveda, A.R., Brahmanpally, B., Kalakanda, P.M., Ramakrishna, K., Chinnapaka, V.R.D., 2017. Incidence & prognosis of acute kidney injury in individuals of snakebite in a tertiary care hospital in India. Indian J. Med. Res. 146 (6), 754–758. https://doi.org/10.4103/ijmr.IJMR_1581_16.
- Quintana-Castillo, J.C., Estrada-Gómez, S., Cardona-Arias, J.A., 2020. Economic evaluations of interventions for snakebites: a systematic review. Clinicoecon Outcomes Res 12, 547–554. https://doi.org/10.2147/CEOR.S259426.
- Sachett, J.A.G., Mota da Silva, A., Dantas, A.W.C.B., Dantas, T.R., Colombini, M., Moura da Silva, A.M., Monteiro, W.M., Bernarde, P.S., 2020a. Cerebrovascular accidents related to snakebites in the amazon-two case reports. Wilderness Environ. Med. 31 (3), 337–343. https://doi.org/10.1016/j.wem.2020.04.009.
- Sachett, J.A.G., Val, F.F., Alcântara, J.A., Cubas-Vega, N., Montenegro, C.S., da Silva, I. M., de Souza, T.G., Santana, M.F., Ferreira, L.C.L., Monteiro, W.M., 2020b. Bothrops atrox snakebite: how a bad decision may lead to a chronic disability: a case report. Wilderness Environ. Med. 31 (3), 317–323. https://doi.org/10.1016/j. wem.2020.03.001.
- Saz-Parkinson, Z., del Pino Luengo, M., López-Cuadrado, T., Andújar, D., Carmona-Alférez, R., Flores, R.M., Amate, J.M., 2012. Approach to the epidemiology of venomous bites in Spain. Toxicon 60 (4), 706–711. https://doi.org/10.1016/j. toxicon.2012.03.021.
- Seneviratne, U, Dissanayake, S, 2002. Neurological manifestations of snake bite in Sri Lanka. J. Postgrad. Med. 48 (4), 275–279.
- Sharma, S.K., Chappuis, F., Jha, N., Bovier, P.A., Loutan, L., Koirala, S., 2004. Impact of snake bites and determinants of fatal outcomes in southeastern Nepal. Am. J. Trop. Med. Hyg. 71 (2), 234–238. https://doi.org/10.4269/ajtmh.2004.71.234. (Accessed 1 April 2021).
- Sinha, R., Nandi, M., Tullus, K., Marks, S.D., Taraphder, A., 2009. Ten-year follow-up of children after acute renal failure from a developing country. Nephrol. Dial. Transplant. 24 (3), 829–833. https://doi.org/10.1093/ndt/gfn539.
- Snow, R.W., Bronzan, R., Roques, T., Nyamawi, C., Murphy, S., Marsh, K., 1994. The prevalence and morbidity of snake bite and treatment-seeking behaviour among a rural Kenyan population. Ann. Trop. Med. Parasitol. 88, 665–671.
- Spano, S.J., Vohra, R., Macias, F., 2014. Long-term complications of rattlesnake bites: a telephone survey from Central California. Wilderness Environ. Med. 25 (2), 210–213. https://doi.org/10.1016/j.wem.2013.11.004.
- Srirangan, A., Pushpakumara, J., Wanigasuriya, K., 2020. A life-threatening complication due to pulmonary haemorrhage following hump-nosed viper bite. BMC Pulm. Med. 20 (1), 35. https://doi.org/10.1186/s12890-020-1070-9. PMID: 32033543; PMCID: PMC7006151.
- Stienstra, Y., Steinhorst, J., Aglanu, L.M., Ravensbergen, S.J., Dari, C.D., Abass, K.M., Mireku, S.O., Ken, J.A.P., Enuameh, Y.A.K., Blessmann, J., Harrison, R.A., Amuasi, J. H., 2021. 'The medicine is not for sale': practices of traditional healers in snakebite envenoming in Ghana. PLoS Neglected Trop. Dis. (in press).
- Tochie, et al., 2017. The neglected burden of snakebites in Cameroon: a review of the epidemiology, management and public health challenges. BMC Res. Notes 10, 405. https://doi.org/10.1186/s13104-017-2718.
- Vaiyapuri, S., Vaiyapuri, R., Ashokan, R., Ramasamy, K., Nattamaisundar, K., et al., 2013. Snakebite and its socio-economic impact on the rural population of Tamil nadu, India. PloS One 8 (11), e80090. https://doi.org/10.1371/journal. pone.0080090.
- van Oirschot, J., Ooms, G.I., Okemo, D.J., Waldmann, B., Reed, T., 2021. An exploratory focus group study on experiences with snakebites: health-seeking behaviour and challenges in rural communities of Kenya. Trans. R. Soc. Trop. Med. Hyg. 115 (6), 613–618. https://doi.org/10.1093/trstmh/trab059.

Waiddyanatha, S., Silva, A., Siribaddana, S., Isbister, G.K., 2019. Long-term effects of snake envenoming. Toxins 11 (4), 193. https://doi.org/10.3390/toxins11040193.

Weant, K.A., Bowers, R.C., Reed, J., Braun, K.A., Dodd, D.M., Baker, S.N., 2012 May. Safety and cost-effectiveness of a clinical protocol implemented to standardize the

A. Kasturiratne et al.

use of Crotalidae polyvalent immune Fab antivenom at an academic medical center. Pharmacotherapy 32 (5), 433–440. https://doi.org/10.1002/j.1875-9114.2012.01026.x. Epub 2012 Mar 30.

- Weinstein, S.A., Mirtschin, P.J., Tristram, H., Lawton, L., White, J., 2018. Local morbidity from red-bellied black snake (Pseudechis porphyriacus, Elapidae) envenoming: two cases and a brief review of management. Toxicon 142, 34–41, 10.1016/j.toxicon.2017.12.047. Epub 2017 Dec 19.
- Wijesinghe, C.A., Williams, S.S., Kasturiratne, A., Dolawaththa, N., Wimalaratne, P., Wijewickrema, B., Jayamanne, S.F., Isbister, G.K., Dawson, A.H., Lalloo, D.G., de Silva, H.J., 2015. A randomized controlled trial of a brief intervention for delayed psychological effects in snakebite victims. PLoS Neglected Trop. Dis. 9, e0003989.
- Williams, S.S., Wijesinghe, C.A., Jayamanne, S.F., Buckley, N., Dawson, A., Lalloo, D.G., de Silva, H.J., 2011. Delayed psychological morbidity associated with snakebite envenoming. PLoS Neglected Trop. Dis. 5 (8), e1255.
- Wongtongkam, N., Wilde, H., Sitthi-Amorn, C., Ratanabanangkoon, K., 2005. A study of 225 Malayan pit viper bites in Thailand. Mil. Med. 170 (4), 342–348.
- Yates, V.M., Lebas, E., Orpiay, R., Bale, B.J., 2010. Management of snakebites by the staff of a rural clinic: the impact of providing free antivenom in a nurse-led clinic in Meserani, Tanzania. Ann. Trop. Med. Parasitol. 104 (5), 439–448, 10.1179/ 136485910X12743554760306. PMID: 20819312.
- Yerawar, C., Punde, D., Pandit, A., Deokar, P., 2020. Russell's viper bite & the empty sella syndrome. QJM. hcaa197. https://doi.org/10.1093/qjmed/hcaa197.
- Zeng, F., Chen, C., Chen, X., Zhang, L., Liu, M., 2019. Small incisions combined with negative-pressure wound therapy for treatment of protobothrops mucrosquamatus bite envenomation: a new treatment strategy. Med. Sci. Mon. Int. Med. J. Exp. Clin. Res. 25, 4495–4502. https://doi.org/10.12659/MSM.913579. PMID: 31204383; PMCID: PMC6592139.