Picture story

Spondylo-metaphyseal dysplasia in a 2-year-old Sri Lankan girl

Piyumi Madawala¹, Chanika Lokuhewage¹, Sudarshana Bandara¹, Shobhavi Randeny^{1,2}, Sachith Mettananda^{1,2}

Sri Lanka Journal of Child Health, 2024; 53(2): 181-183

DOI: http://doi.org/10.4038/sljch.v53i2.10804

(Key words: Spondylo-metaphyseal dysplasia, Skeletal dysplasia, Short stature, Platyspondyly)

Introduction

Spondylo-metaphyseal dysplasia is a heterogenous group of rare genetic disorders characterized by malformations of the axial and extra-axial skeleton resulting in vertebral and metaphyseal abnormalities¹. The reported prevalence is less than one in one million worldwide². The disease-causing mutations are mapped to the collagen type II alpha 1 chain (*COL2A1*) gene and transient receptor potential cation channel subfamily V member 4 (*TRPV4*) gene. However, in many patients, the mutations are not identified^{3,4}. Due to the subtleness of the clinical features, the diagnosis of spondylo-metaphyseal dysplasia is only made during childhood when clinical features are apparent⁵. We report a 2-year-old girl with spondylo-metaphyseal dysplasia who had short stature since birth.

Case report

(D

A two-year and seven-month-old Sri Lankan girl has been followed up for extreme short stature since birth. She was born at term to healthy non-consanguineous parents with a birth weight of 1990g (less than -3SD). Antenatal ultrasonography at 28 weeks of gestation revealed a short femur length; however, the antenatal period was uncomplicated. Her length at birth was 40cm (less than -3SD) and the head circumference at birth was 33cm (median to -1SD). She has been short throughout; however, her motor and cognitive development have been age-appropriate. There was no family history of short stature, skeletal or extra-skeletal abnormalities or abnormal body posture in parents or relatives. She was the only child in the family. On examination, her height was 59cm (below -3SD) (Figure 1).

Father's and mother's heights were 166cm and 146cm respectively. The child's height was well below the midparental height range, and the upper-to-lower segment ratio was 1.6:1. Her neck was short, and the chest was visibly

¹Colombo North Teaching Hospital, Ragama, Sri Lanka, ²Department of Paediatrics, Faculty of Medicine, University of Kelaniya, Sri Lanka

*Correspondence: sachith.mettananda@kln.ac.lk

https://orcid.org/0000-0002-0760-0418

(Received on 02 November 2023: Accepted after revision on 22 December 2023)

The authors declare that there are no conflicts of interest Personal funding was used for the project.

Open Access Article published under the Creative Commons

Attribution CC-BY

small with pectus carinatum deformity (Figure 2). Limb examination showed bowlegs with varus deformity and short stubby hands and feet bilaterally.

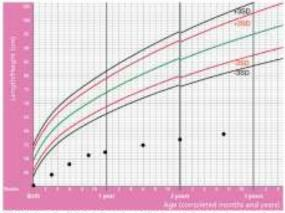

Figure 1: Serial heights plotted in length/height for age chart

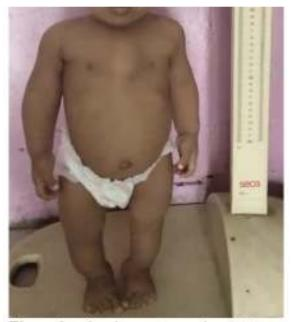

Figure 2: showing extreme short stature, bowlegs and pectus carinatum

She did not have kyphoscoliosis, organomegaly, corneal clouding or joint contractures. Her cardiovascular, abdominal and nervous systems were clinically normal. Haematological and biochemical investigations, including full blood count, electrolytes, renal and liver function tests, calcium, inorganic phosphate and alkaline phosphatase were normal. The skeletal survey revealed generalized platyspondyly involving vertebral bodies (Figure 3), metaphyseal changes of long bones (Figure 4 and Figure 5) and short square iliac wings. The bone age was between 6-12 months and the urinary mucopolysaccharide screen was negative.

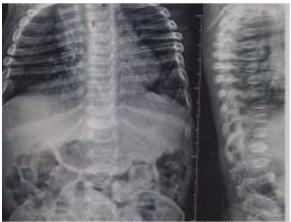

Tigure 3: Anteroposterior and lateral x-rays of thoracolumbar spine howing diffuse platyspondyly, anteriorly rounded/wedged vertebral volies and increased intervertebral disc spaces

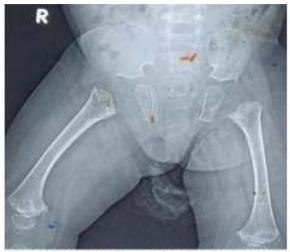

Figure 4: X-ray of pelvis and lower limbs showing short flared iliac wings, irregular hypoplastic acetabular roof and widening, sclerosis and irregularity of metaphysis

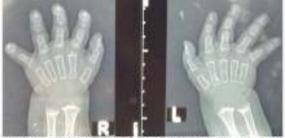

Figure 5: X-rays of both wrist joints showing metaphyseal changes in distalradius and delayed assification of carpal bones

Spondylo-metaphyseal dysplasia was diagnosed based on the disproportionate short stature, small thoracic cavity, pectus carinatum and radiological features of generalized platyspondyly and metaphyseal changes. Molecular genetic testing was not performed due to financial constraints. Parents were counselled and regular paediatric clinic followup was arranged for height monitoring.

Discussion

Spondylo-metaphyseal dysplasia is characterized by metaphyseal dysplasia, generalized platyspondyly and radiographic changes in the spine, pelvis and proximal femur^{1,5}. The child has classic features of spondylo-metaphyseal dysplasia that include short stature, short neck, pectus carinatum, varus deformity of limbs, and waddling gait⁶. Dorsal kyphoscoliosis, also a classic feature, is expected to develop during adolescence. Diagnostic radiographic findings in our case were generalized platyspondyly with anteriorly rounded/wedged vertebral bodies, widening, sclerosis and irregularity of metaphysis and carpal ossification delay^{6,7}.

Kozlowski classified spondylo-metaphyseal dysplasia into seven types based on severity, individual bones involved and transmission pattern¹. Clinical features of our patient resemble spondylo-metaphyseal dysplasia type 1 -Kozlowski type; however, definitive diagnosis can only be made following molecular genetic studies. The differential diagnoses of type 1 include Kniest dysplasia, Jansen type spondyloepiphyseal metaphyseal chondrodysplasia, dysplasia, metatropic dysplasia and Morquio disease. All these diseases exhibit vertebral and metaphyseal abnormalities; however, they also have other features or organ anomalies that were not present in our patient^{8,9}. Morquio disease was excluded in our patient by a negative urine test for mucopolysaccharidosis.

Spondylo-metaphyseal dysplasia does not have a cure. The treatment is targeted at symptomatic therapy, support, and counselling. Potential late complications include kyphoscoliosis and cervical spine instability due to odontoid hypoplasia⁶. Screening x-rays of the cervical and thoracolumbar spine and neck are recommended 2-3 yearly to monitor for cervical spine instability, kyphosis and scoliosis². Affected individuals generally survive into adulthood and have a near-normal life expectancy⁵.

References

- 1. Nural MS, Diren HB, Sakarya O, Yalin T, Dagdemir A. Kozlowski type spondylometaphyseal dysplasia: a case report with literature review. *Diagnostic and Interventional Radiology* 2006; **12**(2): 70-3.
- Ibrahim S, Labelle H, Mac-Thiong JM. Brace treatment of thoracolumbar kyphosis in spondylometaphyseal dysplasia with restoration of vertebral morphology and sagittal profile: a case report. *Spine Journal* 2015; **15**(6): e29-34. https://doi.org/10.1016/j.spinee.2013.08.057 PMid: 24291408

 Dai J, Kim OH, Cho TJ, Schmidt-Rimpler M, Tonoki H, Takikawa K, *et al.* Novel and recurrent TRPV4 mutations and their association with distinct phenotypes within the TRPV4 dysplasia family. *Journal of Medical Genetics* 2010; 47(10): 704-9.
 https://doi.org/10.1136/img.2009.075358

https://doi.org/10.1136/jmg.2009.075358 PMid: 20577006

- Krakow D, Vriens J, Camacho N, Luong P, Deixler H, Funari TL, *et al.* Mutations in the gene encoding the calcium-permeable ion channel TRPV4 produce spondylometaphyseal dysplasia, Kozlowski type and metatropic dysplasia. *American Journal of Human Genetics* 2009; 84(3): 307-15. https://doi.org/10.1016/j.ajhg.2009.01.021
- PMid: 19232556 PMCid: PMC2667978
 5. Guzman CM, Aaron GR. Spondylometaphyseal dysplasia (Kozlowski type): case report. *Pediatruc Dentistry* 1993; 15(1): 49-52.
- Spondylometaphyseal dysplasia, Kozlowski type. Abnormal skeletal phenotypes. Berlin, Heidelberg: Springer Berlin Heidelberg; 2005. p. 897-901.

- Riggs W, Jr., Summitt RL. Spondylometaphyseal dysplasia (Kozlowski). Report of affected mother and son. *Radiology* 1971; 101(2): 375-81. https://doi.org/10.1148/101.2.375 PMid: 5000428
- Panda A, Gamanagatti S, Jana M, Gupta AK. Skeletal dysplasias: A radiographic approach and review of common non-lethal skeletal dysplasias. *World Journal of Radiology* 2014; 6(10): 808-25. https://doi.org/10.4329/wjr.v6.i10.808 PMid: 25349664 PMCid: PMC4209426
- 9. Kamalanathan P, Fernando M, Jayawardena R, Upasena A, Rajindrajith S, Mettananda S. Spondylocostal dysplasia in a 7-year-old Sri Lankan Girl causing restrictive lung disease: A case report and review of the literature. *Case Reports in Medicine* 2020; **2020**: 9241207. https://doi.org/10.1155/2020/9241207 PMid:33082787 PMCid: PMC7558777